Extracting Forceps
Forceps de Extraccion



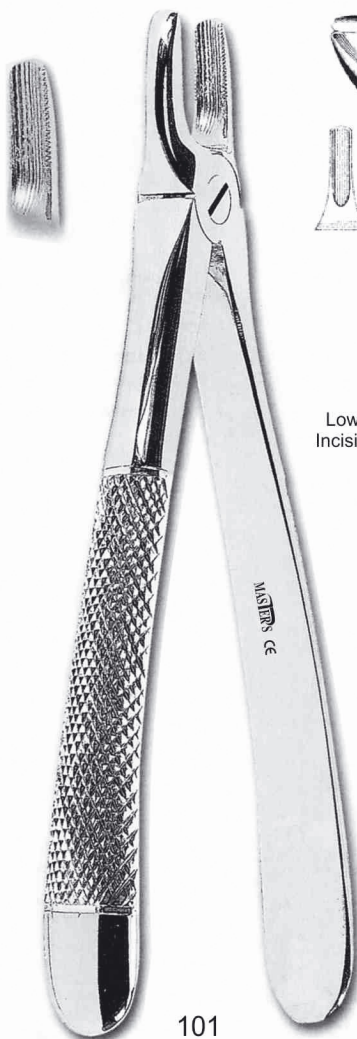

101
Fig. 1
Upper Centrals & Canines
Incisivos y caninos superiores



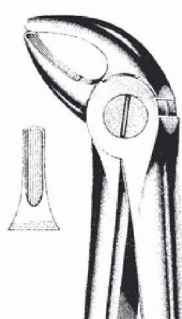

104
Fig. 4
Lower Centrals & Canines
Incisivos y caninos inferiores



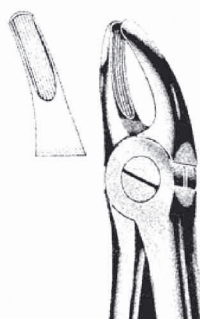

105
Fig. 7
Upper Premolars
Premolares Superiores



106
Fig. 8
Lower Premolar
Premolares Inferiores



107
Fig. 13
Lower Premolar
Premolares Inferiores



108
Fig. 17
Right Upper Molars
Molares Superiores Derechos



109
Fig. 18
Left Upper Molars
Molares Superiores Izquierdos



113
Fig. 21
Lower Molars
Molares Inferiores



114
Fig. 22
Lower Molars
Molares Inferiores



122
Fig. 33
Lower Roots
Raices Inferiores



123
Fig. 33A
Lower Roots
Raices Inferiores



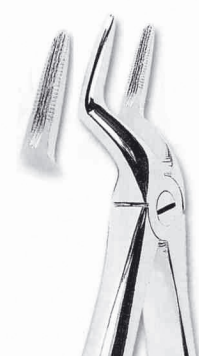

130
Fig. 51A
Upper Roots Narrow Beak
Raices Superiores

Extracting Forceps **Forceps de Extraccion**



129
Fig. 51
 Upper Roots
 Raíces Superiores



137
Fig. 67
 Upper Wisdom
 Perceros Molares Superiores



67L
Fig. 67L
 Left Third Upper Molars
 Terceros Molares Superiores Izquierdos



67R
Fig. 67R
 Right Third Upper Molars
 Terceros Molares Superiores Derechos



139
Fig. 73
 Right Third Upper Molars
 Terceros Molares Superiores Derechos



142
Fig. 74N
 Lower Incisors & Roots
 Raíces inferiores



143
Fig. 75
 Lower Pre Molars & Canines
 Caninos y premolares inferiores



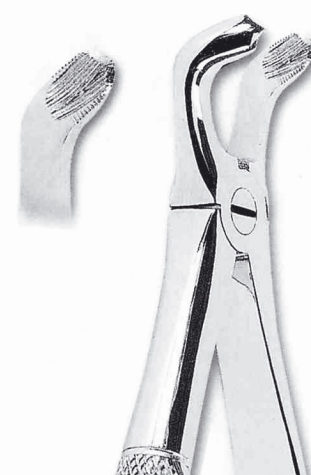

146
Fig. 79
 Lower Wisdom
 Terceros Molares inferiores



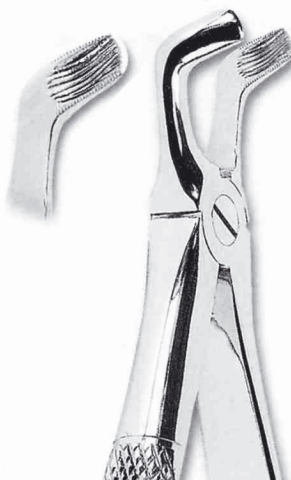

147
Fig. 79A
 Lower Wisdom
 Terceros Molares inferiores



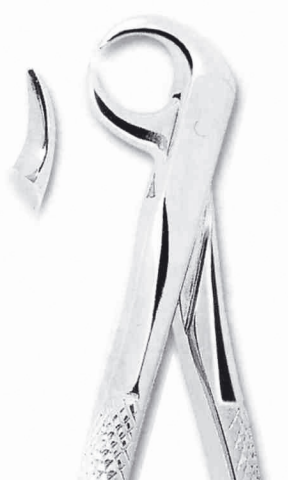

150
Fig. 86C (Pico de Loro)
 Lower Molars
 Molares inferiores

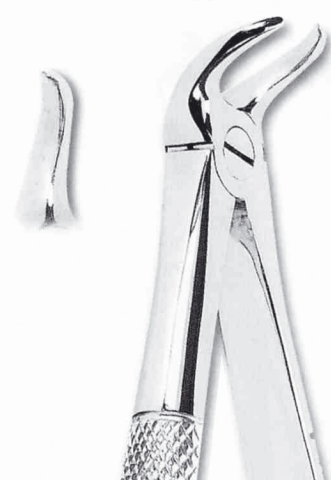

151
Fig. 87
 Cowhorn Beak
 Molares inferiores cariabos con coronas rotas



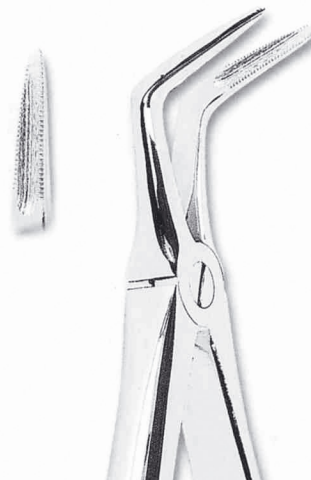

145(FOR)
Fig. 145
 Lower Roots
 Raíces inferiores

Extracting Forceps Forceps de Extraccion



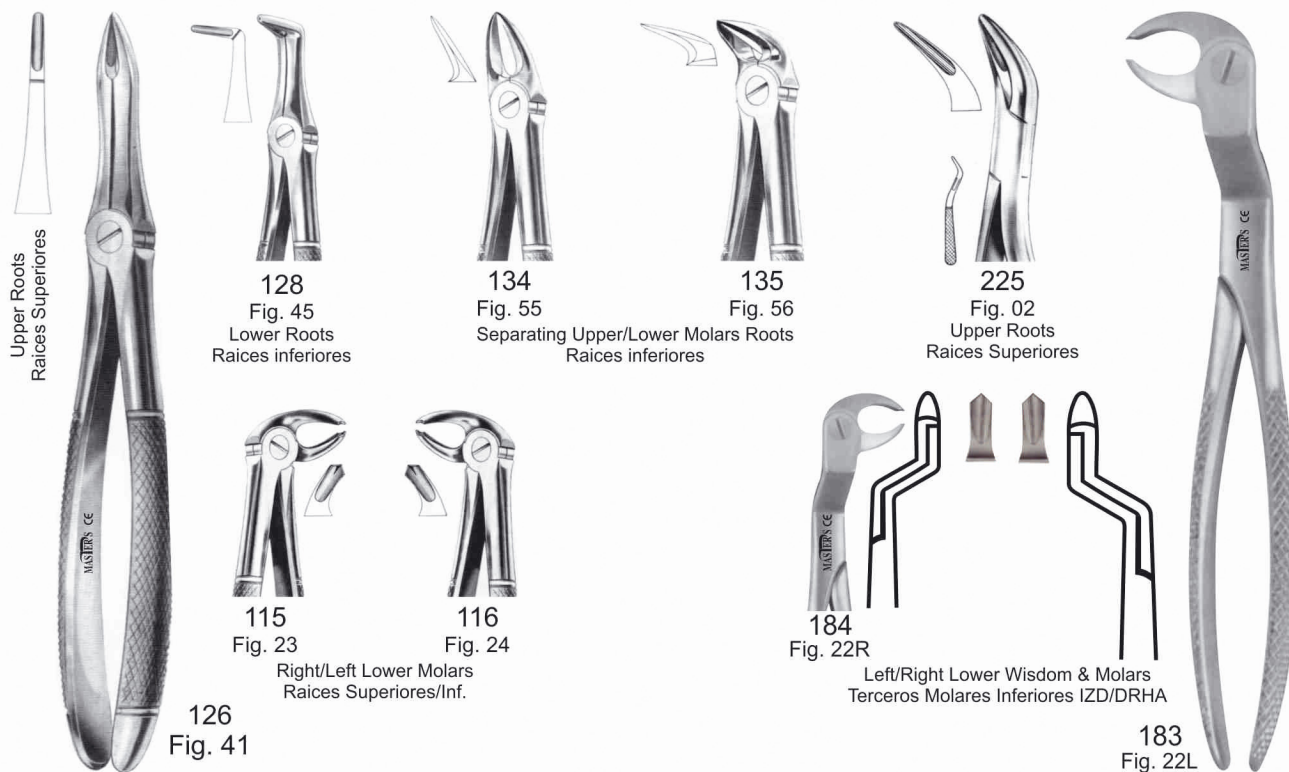

Extracting Forceps (Children) Forceps de Extraccion (Niño)

